

Complete this EMS Report as you play through the Emergency Medical Services scene of The Golden Hour game.

med-reader

GLOSSARY <input type="text"/> Enter search term Notes <input type="button" value="EMS"/> <input type="button" value="CT scan"/> <input type="button" value="Surgery"/> Reports <input type="button" value="EMS report"/> <input type="button" value="CT report"/> <input type="button" value="Post-surgery"/>	EMS REPORT PATIENT INFO. Name: <input type="text" value="Quinn Shepard"/> Age: <input type="text"/> Sex: <input type="text"/> NATURE OF CALL <input type="radio"/> Emergency <input type="radio"/> Non-emergency CAUSE OF INJURY <input type="radio"/> Trauma <input type="radio"/> Burns <input type="radio"/> Poisoning <input type="radio"/> Drowning <input type="radio"/> Seizure <input type="radio"/> Cardiac <input type="radio"/> Other	VITAL SIGNS Airway <input type="text"/> Breathing <input type="text"/> Circulation (BP) <input type="text"/> Pupillary reflex Left: <input type="text"/> Right: <input type="text"/> GCS score Eye: <input type="text"/> Verbal: <input type="text"/> Motor: <input type="text"/> Total: <input type="text"/> <input type="text"/>	TRANSPORTED BY <input type="radio"/> Ground ambulance <input type="radio"/> Medical helicopter <input type="radio"/> Boat <input type="radio"/> Snowmobile <input type="radio"/> Other SAFETY EQUIP. USED <input type="radio"/> Flotation device <input type="radio"/> Helmet <input type="radio"/> Seat belt <input type="radio"/> Airbag deployed <input type="radio"/> None
--	--	---	---

< Page 1 >

Complete this page AFTER you have submitted the report above and spoken with Dr. Picotte in The Golden Hour game. To complete your report, you must write a scientific explanation to answer **“What should be done next for the patient?”** Use the table below to organize your information. Under **“Medical Recommendation”**, use this information to write your full scientific explanation using complete sentences. Be sure to: make a CLAIM, provide EVIDENCE and explain your REASONING.

CLAIM	EVIDENCE	REASONING
MEDICAL RECOMMENDATION		

Complete this CT Report as you play through the CT Scan scene of The Golden Hour game.

med-reader

GLOSSARY

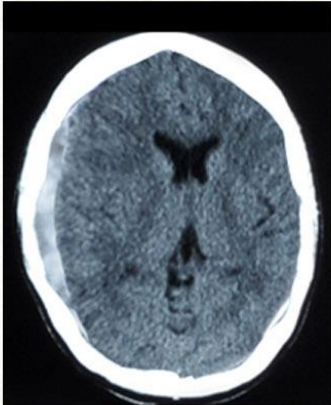
Enter search term

Notes

Reports

CT REPORT - HEAD

Patient: Quinn Shepard



DIAGNOSIS

Normal

Concussion

Diffuse Axonal Injury

Mass Tumor

Foreign Object

Hematoma

Subdural

Epidural

LOCATION

Side

Left

Right

Lobe

Frontal

Temporal

Parietal

Occipital

SUMMARY (See answer choices below)

The CT scans show the presence of on the side of the head, indicating the occurrence of a near the lobe of the brain. The shape indicates that the hematoma is , located between the and the .

< Page 1 >

SUMMARY (for each blank select the best answer choice)

#1	#2	#3	#4	#5	#6	#7	#8
a) bone fragments b) blood c) fluid d) tumor	a) right b) left	a) contusion b) hematoma c) mass/tumor	a) frontal b) parietal c) occipital d) temporal	a) crescent b) convex	a) epidural b) subdural	a) brain b) skull c) skin	a) dura mater b) skull c) brainstem

Complete this page AFTER you have submitted the report above and spoken with Dr. Picotte in The Golden Hour game.

To complete your report, you must write a scientific explanation to answer **“What should be done next for the patient?”** Use the table below to organize your information. Under **“Medical Recommendation”**, use this information to write your full scientific explanation using complete sentences. Be sure to: make a CLAIM, provide EVIDENCE and explain your REASONING.

CLAIM	EVIDENCE	REASONING
MEDICAL RECOMMENDATION		

Complete this Post-Surgery Report as you play through the Surgery scene of The Golden Hour game.

med-reader

GLOSSARY

Enter search term

Notes

EMS

CT scan

Surgery

Reports

EMS report

CT report

Post-surgery

POST-SURGERY REPORT

Patient: Quinn Shepard

INDICATIONS FOR SURGERY

- Low blood pressure
- Pupil response abnormal
- GCS score low
- CT scan abnormal
- Open head wound

OPERATIVE FINDINGS (See answer choices below)

Skull

Dura mater

Brain

Hematoma

DETAILED PROCEDURE (See answer choices below)

The patient was brought to the operating room and put under general anesthesia. The head was draped and prepped in a three-pin holder in the usual fashion. The was sterilized with and then marked and cut with a . After were applied to prevent bleeding, a bone flap of the was removed and sent to the laboratory for analysis. was applied to prevent bleeding from the . The was opened with a . We identified a subdural hematoma, which was removed by . A was applied to prevent bleeding. Finally, the surgery site was closed without replacing the bone flap.

< Page 1 >
Submit

OPERATIVE FINDINGS (for each item select the best description)			
Skull: A. fractured B. appeared normal	Dura mater: A. intact B. damaged	Brain: A. appeared normal B. appeared bruised C. lacerated	Hematoma: A. near occipital lobe B. near temporal lobe C. near frontal lobe
DETAILED PROCEDURE (use each word once to complete the paragraph above)			
A. bone edge B. bone wax C. dura mater D. dura scalpel E. iodine and alcohol F. irrigation and suction G. raneey clips H. scalp I. scalpel J. skull K. surgical sponge			

Complete this page AFTER you have submitted the report above and spoken with Dr. Picotte in The Golden Hour game.

To complete your report, you must write a scientific explanation to answer **“What kinds of difficulties might we expect the patient to have during recovery?”**

Use the table below to organize your information. Under “Medical Recommendation”, use this information to write your full scientific explanation using complete sentences. Be sure to: make a CLAIM, provide EVIDENCE and explain your REASONING.

CLAIM	EVIDENCE	REASONING
MEDICAL RECOMMENDATION		